
27/A






5




22
23
P
20
21


Dr.Moslim © 2008
18
مكتبة المجد


Dr.Moslim © 2008
12
7
C
2
4
D
E
G
F
5
مكتبة المجد


Dr.Moslim © 2008
9
1
13
19
مكتبة المجد






4
11
12
7


12
7
C
D
E
4
2
G
F
5

Figure 19 (Leg anterolateral view)



1. Tibialis anterior.
2. Extensor hallucis longus
3. Extensor digitorum longus.
4. Peroneus tertius.
5. Extensor digitorurn brevis.
6. Extensor hallucis brevis.
7. Anterior tibial artery.
8. Anterior tibial nerve.
9.Dorsalis pedis artery.
10. Musculocutaneus nerve.
11. Peroneus longus.
12. Peroneus brevis.
13. Tibialis posterior.
14. Flexor digitorum longus.
15. Posterior tibial nerve.
16. Posterior tibial artery.
17. Flexor hallucis longus.
18. Tendocalcaneus.
19. Flexor retinaculum.
20. Lateral head of gastrocenemius.
21. Medial head of gastrocenemius.
22. Biceps femoris.
23. Semitendinosus.
A. Lateral intermuscular septum.
B. Medial surface of shaft of tibia.
C. Subcutaneous triangle of fibula.
D. Lateral malleoulus.
E. Superior peroneal retinaculum.
F. Inferior peroneal retinaculum.
G. Calcaneus.
P. Medial popliteal nerve.



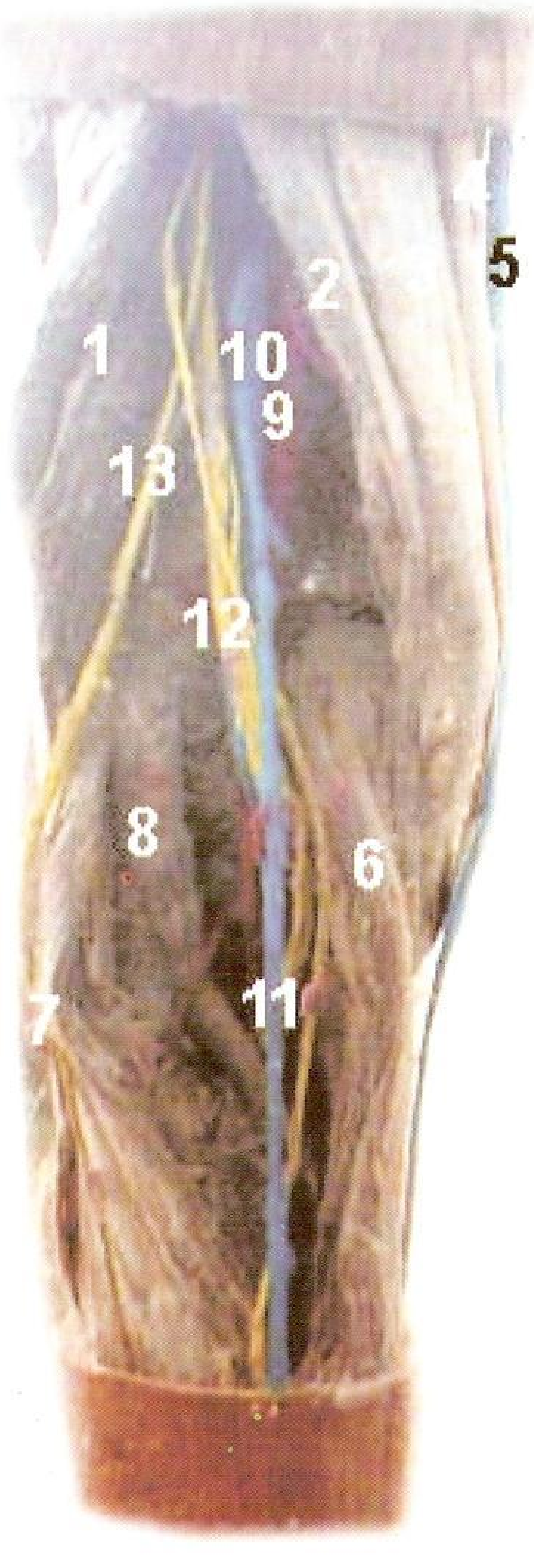




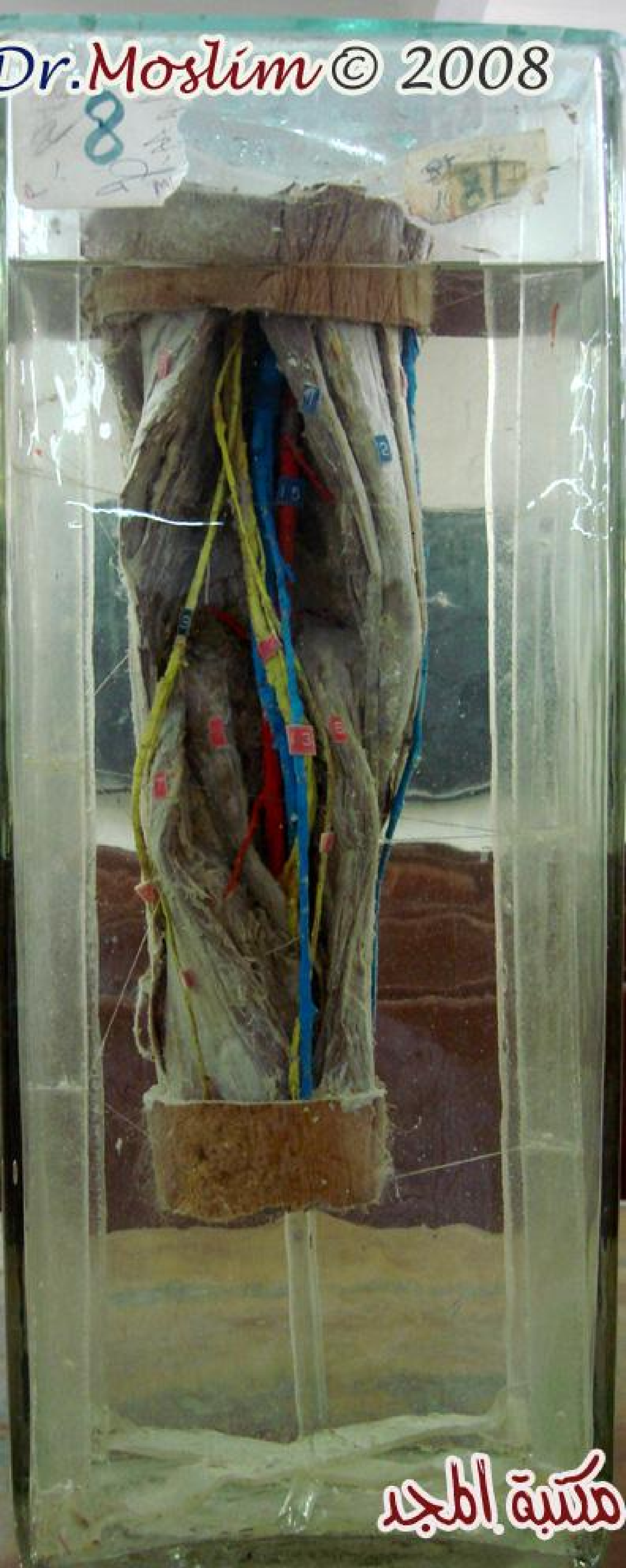


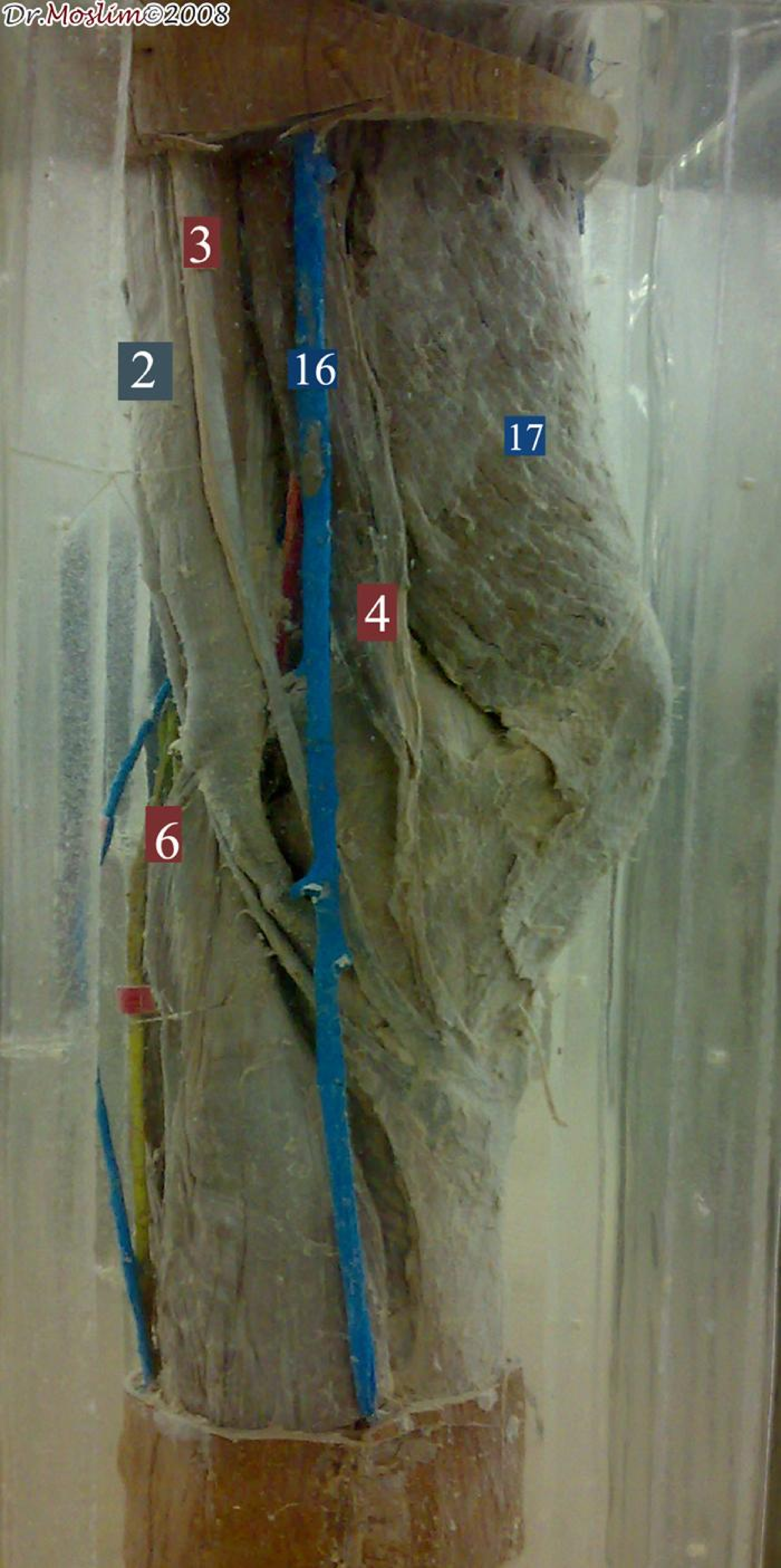
Figure 8 (Left popliteal fossa)





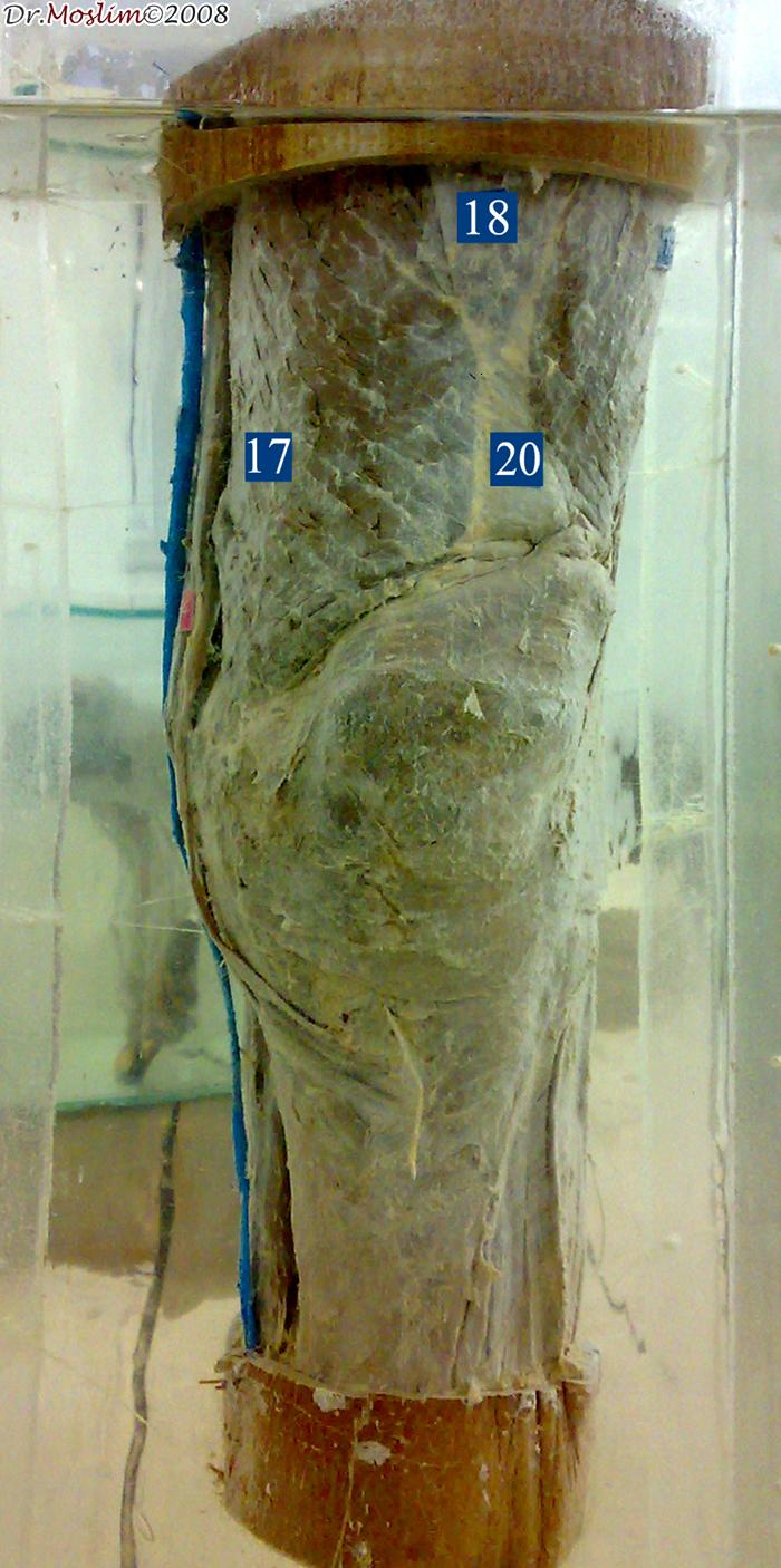
1. Biceps femoris.
2. Semitendenosus.
3. semimembranosus.
4. Gracilis.
5. Great saphenous vein.
6. Medial head of gastrocnemius.
7. lateral head of gastrocnemius.
8. plantearis.
9. Popliteal artery.
10. popliteal vein.
11. Short saphenous vein.
12. Medial popliteal nerve.
13. Lateral popliteal nerve.
19. Rectus femoris.
20. Quadriceps tendon





Dr.Moslim©2008
3
2
16
17
4
6

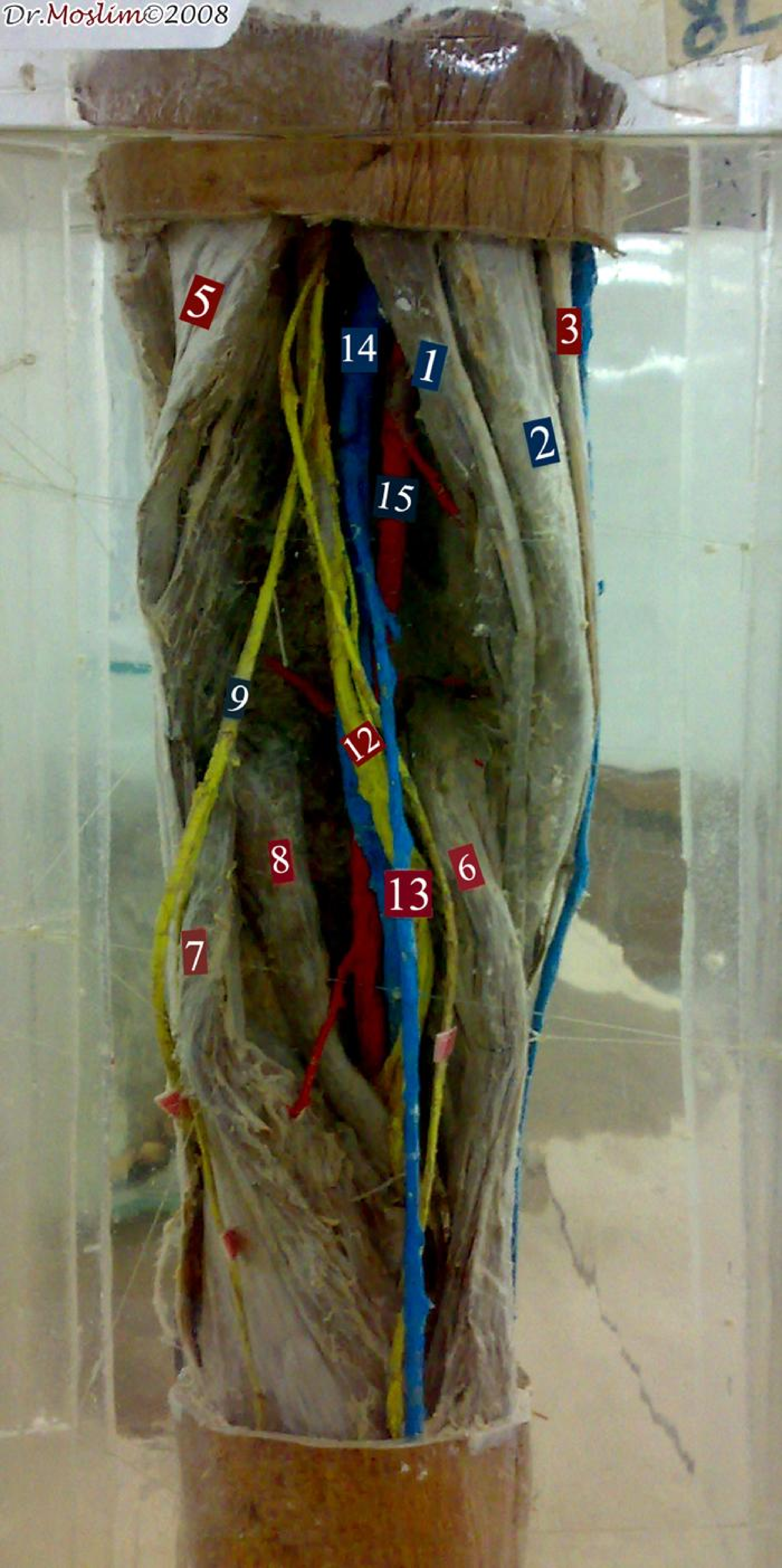

Dr.Moslim©2008
3
2
6
17
4
1



Dr.Moslim©2008
18
17
20



18
20


Dr.Moslim©2008
5
14
1
3
2
15
9
12
8
6
13
7


Dr.Moslim©2008
2
15
13


1
2
13
10
9
12


Dr.Moslim © 2008
مكتبة المجد


Dr.Moslim © 2008
10/A
23
C
مكتبة المجد


Dr.Moslim © 2008
A
2 3
C
مكتبة المجد

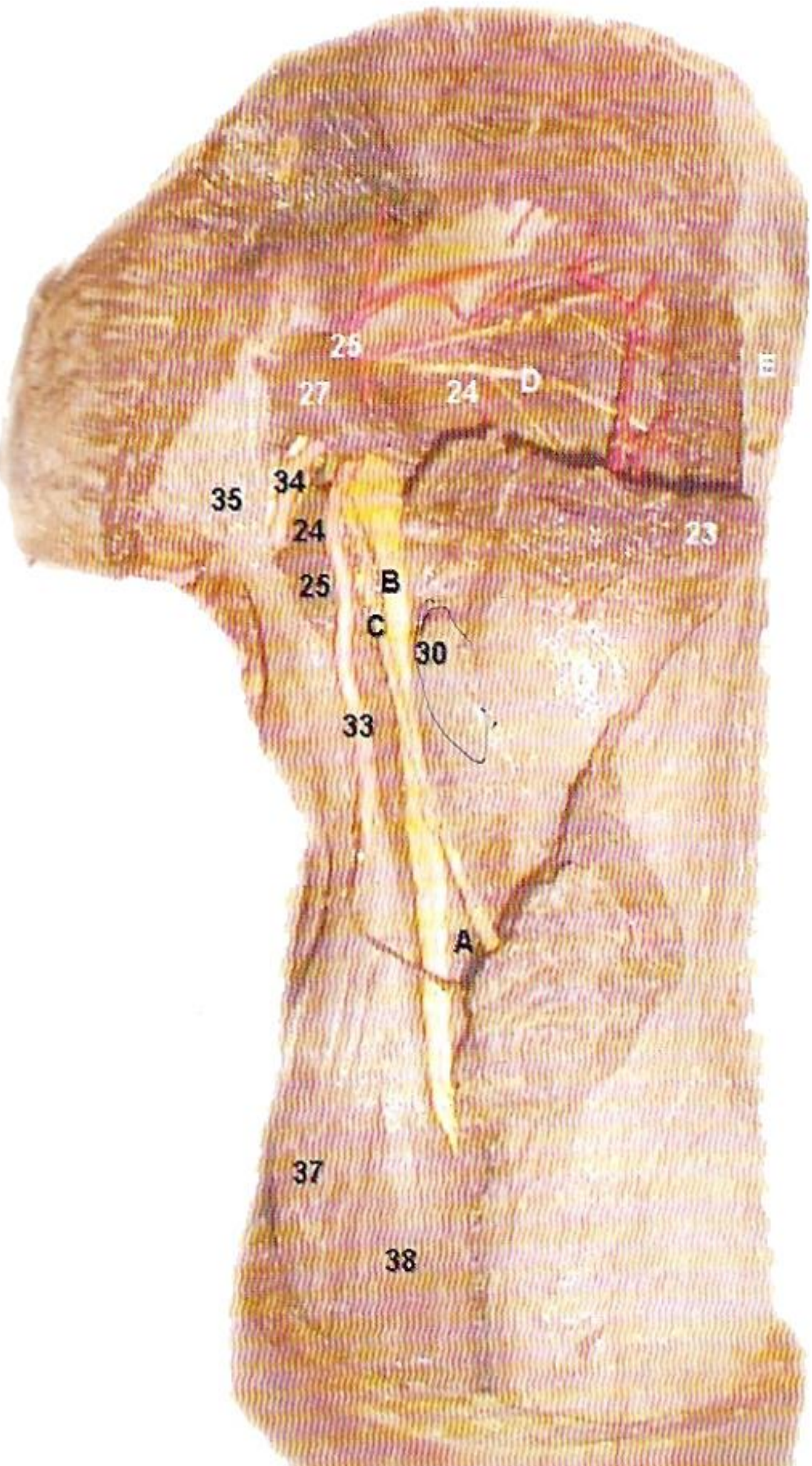





10L



Figure 20 (Gluteal region)



23. Gluteus medius.
24. Gluteus minimus.
25. Superior gluteal artery.
26. Superior gluteal nerve.
27. Piriformis.
28. Tendon of obturator internus.
29. Inferior gemellus.
30. Quadratus femoris.
31. Sciatic nerve.
32. Inferior gluteal nerve.
33. Inferior gluteal artery.
34. Pudendal nerve, Internal pudendal artery & nerve to obturator internus.
35. Sacrotuberus ligament.
36. Biceps femoris.
37. Semitendinosus.
38. Semimembranosus.
39. Adductor magnus.
40. Gracilis.

A. Addudtor magnus.
B. Sciatic nerve.
C. Posterior cutaneus nerve of thigh.
D. Superior gluteal nerve
E. Tensor fascia lata.


Dr.Moslim © 2008
12/4
مكتبة المجد


Dr.Moslim © 2008
مكتبة المجد

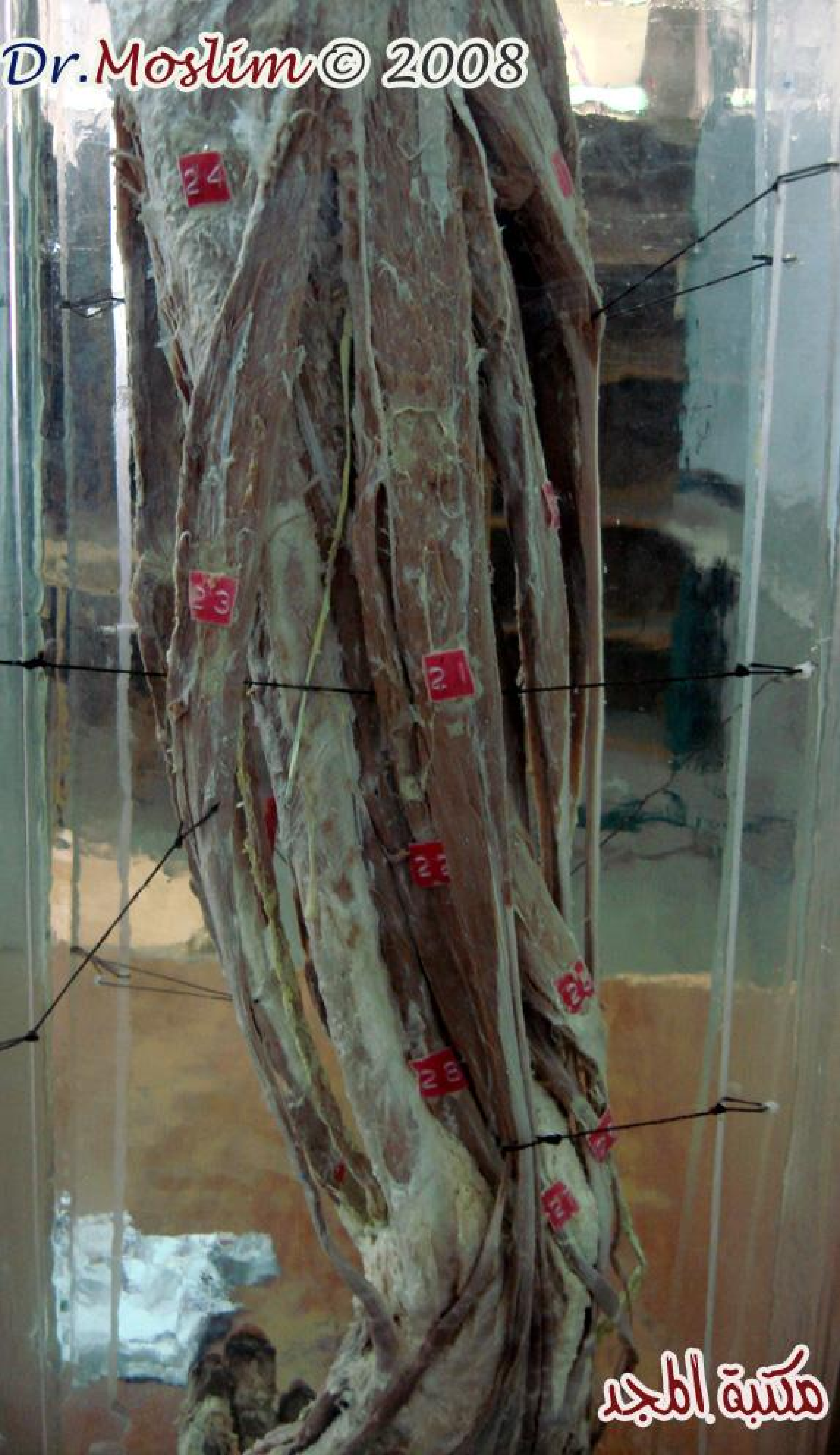



Dr.Moslim © 2008
مكتبة المجد


Dr.Moslim © 2008
30
3
مكتبة المجد


9
11
14




Dr.Moslim © 2008
24
23
21
28
مكتبة المجد





Dr.Moslim © 2008
12/4
مكتبة المجد


12/4


Dr.Moslim © 2008
2
1
10
5
13
4
3
14
مكتبة المجد

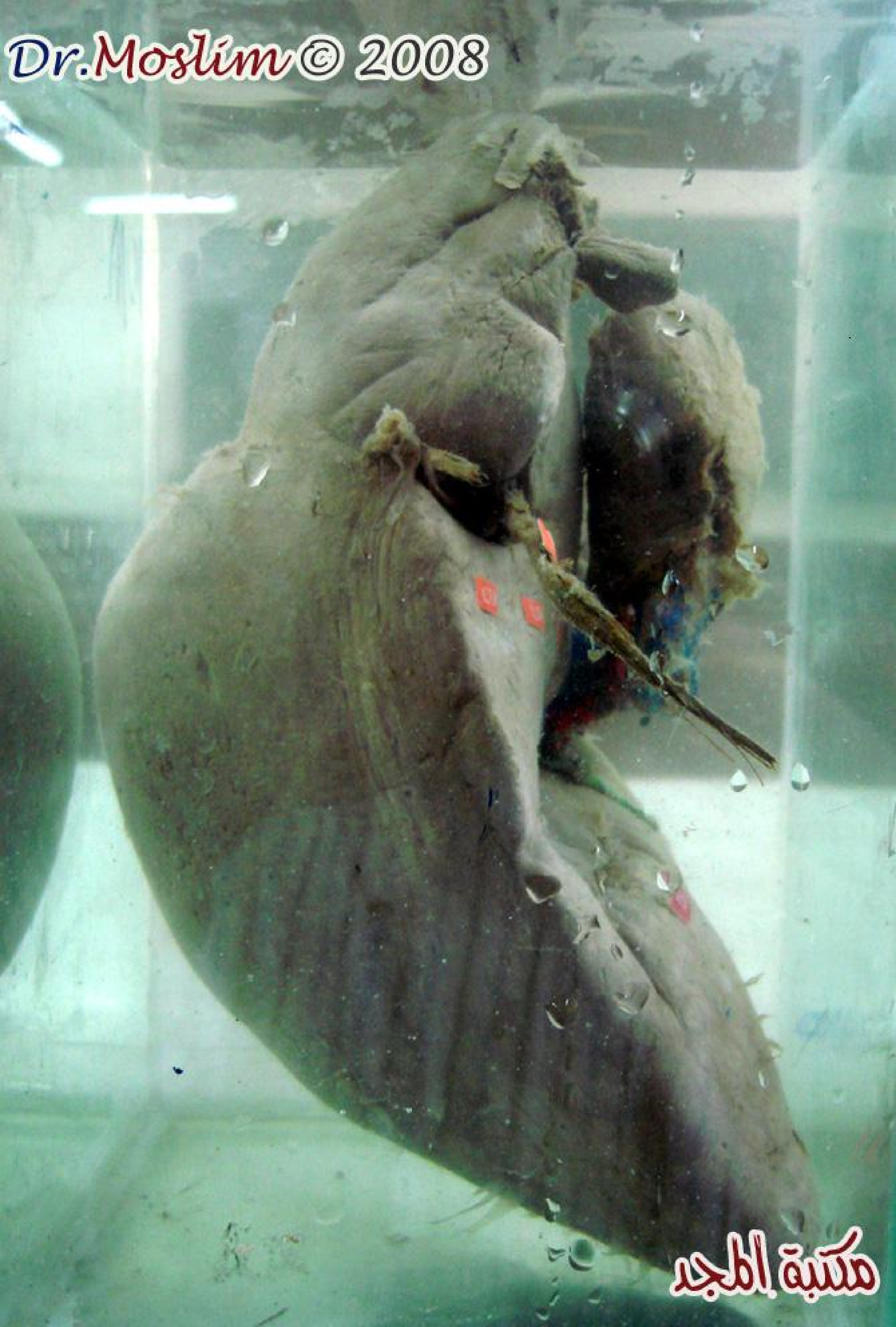


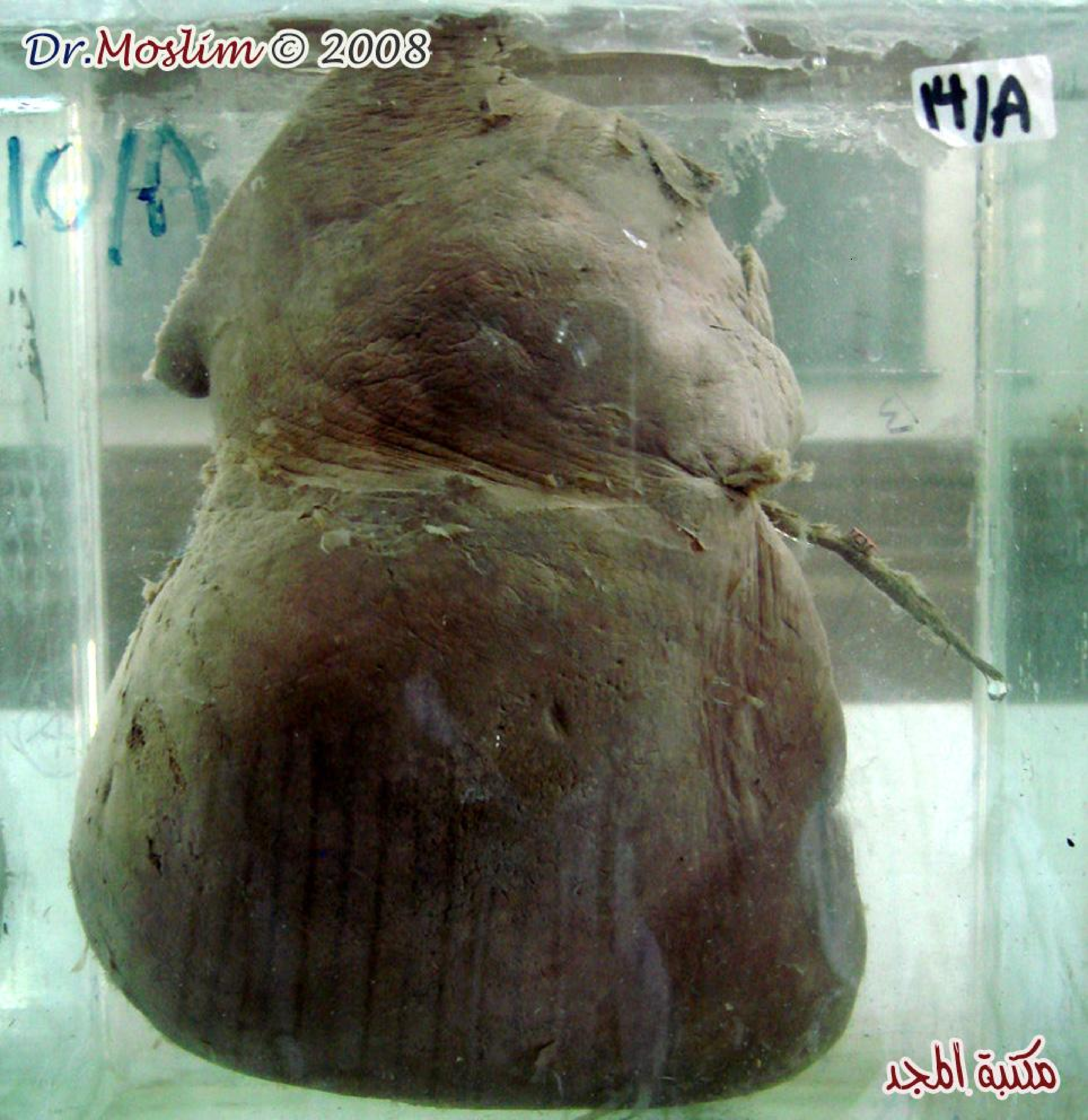

Dr.Moslim © 2008
18
20
17
19
21
15
مكتبة المجد

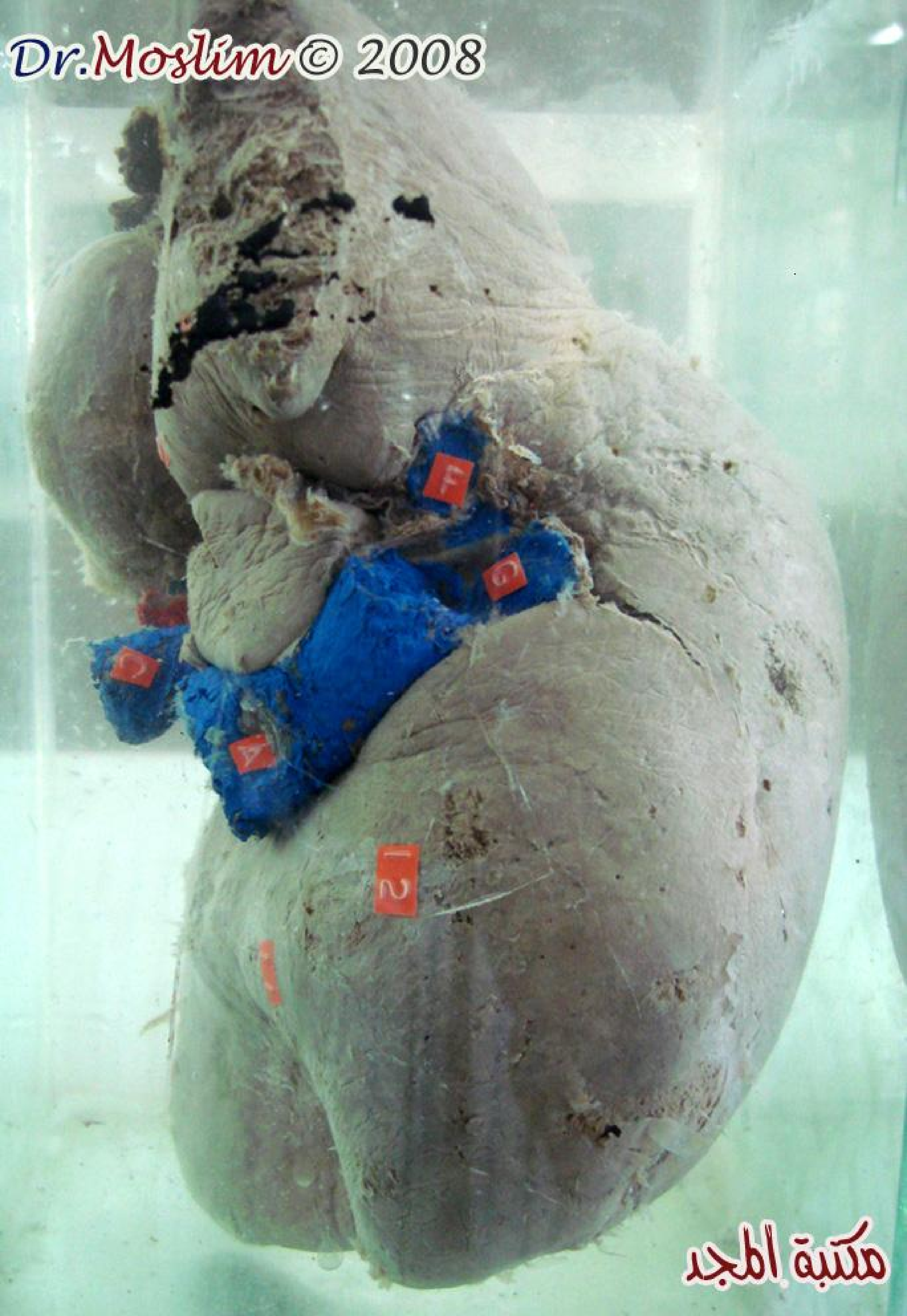


Dr.Moslim © 2008
13/4
مكتبة المجد






Dr.Moslim © 2008
مكتبة المجد


Dr.Moslim © 2008
مكتبة المجد





21 H

1	**Superior choncea**	**14**	**Myelohyoid**	**29**	**Spinal accessory**
2	Middle choncea	16	Sternomastoid	30	Cervical plexus
3	Inferior choncea	17	External jagular vien	31	Brachial plexus
4	Hard palate	18	Submandibular salivary gland	32	Scalenuis Meduis
5	Soft palate	19	Facial artery	33	Levator scapulea
6	Genioglossus	20	Thyrohyoid	34	Splenius capitis
7	Salpingiopharengeal fold	21	Masseter	35	Trapezuis
8	Sphenoidal air sinus	23	Cricothyroid muscle	A	Hypoglossal nerve
9	Basilar part of occipital bone	24	Subclavien vien	B	Buccinator
11	Hyoglossus	25	Scaleneus anterior	P	Parotid duct
12	Anterior facial vien	26	Internal jagular vien	H	Temporalis
13	Orbicularis oris	28	Vagus nerve	S	Superior labial artery
				T	Orbicularis occuli

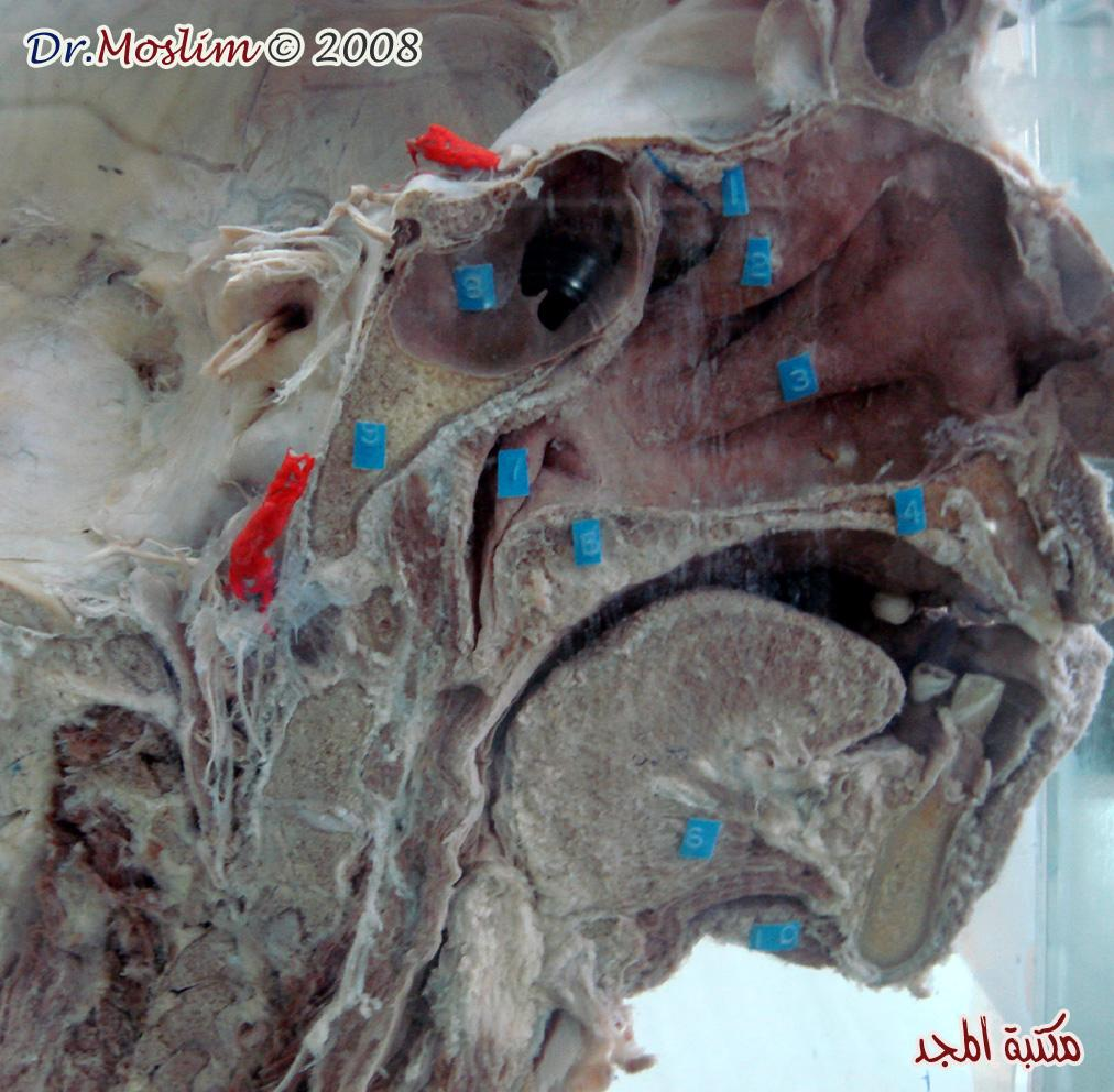

Dr.Moslim © 2008
مكتبة المجد


Dr.Moslim © 2008
15
18
14
A
33
29
32
26
25
23
24
مكتبة المجد








Dr.Moslim © 2008
1
2
3
4
5
6
7
مكتبة المجد




27
25
26
24
A
C
D



Dr.Moslim © 2008
مكتبة المجد




Dr.Moslim © 2008
2
5
مكتبة المجد



